



PITX2-related Axenfeld-Rieger Syndrome with a Novel Pathogenic Variant (c.475_476delCT)

Jong Eun Park, M.D.^{1,*}, Eun Jung Lee, M.D.^{2,*}, Chang-Seok Ki, M.D.¹, and Changwon Kee, M.D.²

Departments of Laboratory Medicine and Genetics¹ and Ophthalmology², Samsung Medical Center, Sungkyunkwan University School of Medicine, Seoul, Korea

Dear Editor,

Axenfeld-Rieger syndrome (ARS) is a rare autosomal dominant disorder characterized by ophthalmologic anterior segment abnormalities and extraocular findings, including dental anomalies, cardiovascular outflow tract malformations, and craniofacial abnormalities [1]. Mutations in paired like homeodomain 2 (*PITX2*) and forkhead box C1 (*FOXC1*) genes, which play important roles in embryonic development, are responsible for causing ARS [2]. Affected individuals with *PITX2* mutations typically have systemic abnormalities in addition to ophthalmologic issues, while *FOXC1* mutations are mainly associated with ocular lesions [3].

PITX2 is a member of the paired class of homeodomain transcription factors and affects the development of various anterior segment tissues that originate from the neural crest as well as several extraocular tissues such as the heart [4]. Missense, nonsense, and frameshift pathogenic variants of *PITX2* have been identified in ARS [5]. These pathogenic variants are thought to affect the expression of *PITX2*.

In Korea, one family with *PITX2*-related ARS and two families

with *FOXC1*-related ARS have been reported [6-8]. Here, we present the clinical findings of a Korean ARS family carrying a novel pathogenic *PITX2* variant.

The proband (I-1) was a 46-year-old woman who had been treated for several years for glaucoma in the right eye. The patient had been blind in the left eye for the last 10 years and lacked a detailed medical history. At ophthalmologic examination, the patient showed corneal opacity in both eyes, with more severe presentation in the left eye. Visual acuity was 20/100 in the right eye, with no light perception in the left eye. Intraocular pressure (IOP) was 30 mmHg in the right eye. The right eye showed corneal endothelial decompensation, posterior embryotoxon, iris atrophy, and corectopia. She underwent corneal transplant for the right eye. One year later, she underwent glaucoma surgery because of uncontrolled IOP elevation. The patient had no systemic findings.

The 22-year-old second daughter (III-2) of the proband underwent ophthalmic examination because of her mother's ocular history. Visual acuity was 20/20 in both eyes. Anterior seg-

Received: June 4, 2017

Revision received: July 6, 2017

Accepted: November 29, 2017

Corresponding author: Chang-Seok Ki

Department of Laboratory Medicine and Genetics, Samsung Medical Center, Sungkyunkwan University School of Medicine, 81 Irwon-ro, Gangnam-gu, Seoul 06351, Korea
Tel: +82-2-3410-2709, Fax: +82-2-3410-2719, E-mail: changski@skku.edu

Co-corresponding author: Changwon Kee

Department of Ophthalmology, Samsung Medical Center, Sungkyunkwan University School of Medicine, 81 Irwon-ro, Gangnam-gu, Seoul 06351, Korea
Tel: +82-2-3410-3569, Fax: +82-2-3410-0074, E-mail: ckee@skku.edu

*These authors contributed equally to this work.

© Korean Society for Laboratory Medicine.

This is an Open Access article distributed under the terms of the Creative Commons Attribution Non-Commercial License (<http://creativecommons.org/licenses/by-nc/4.0>) which permits unrestricted non-commercial use, distribution, and reproduction in any medium, provided the original work is properly cited.

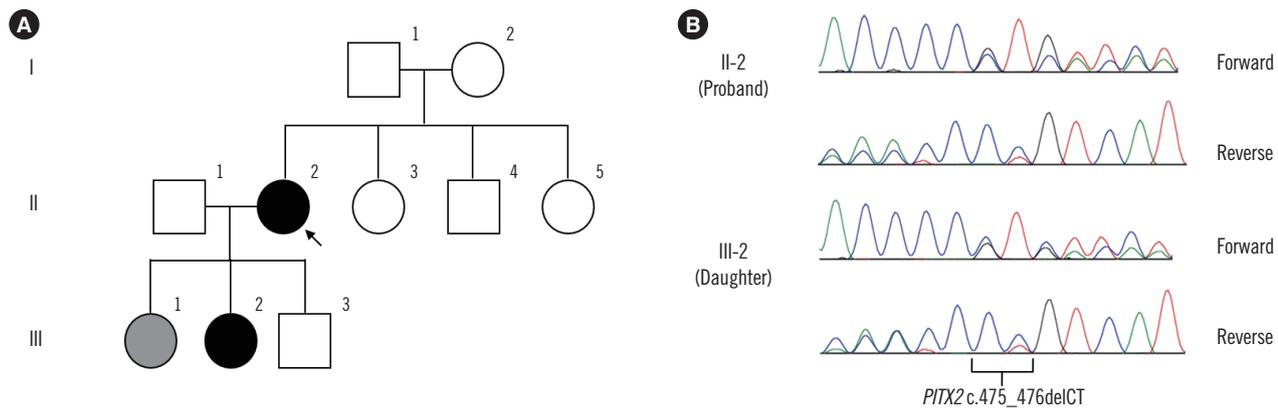

Fig. 1. Pedigree of the family with Axenfeld-Rieger syndrome (ARS) and results of *PITX2* mutation analysis for the proband and proband's second daughter. (A) Open symbols indicate no signs or symptoms of ARS. Filled symbols represent affected individuals. Grey symbols indicate an individual who likely carries, but was not tested for, the *PITX2* mutation. The arrow indicates the proband. (B) Sequencing analysis identified c.475_476delCT (p.Leu159Valfs*39) mutation.

ment examination revealed posterior embryotoxon in both eyes, but no other abnormalities or glaucomatous optic nerve damage were found. Detailed glaucoma investigation, including visual field testing, revealed no abnormal signs. The patient showed microdontia, but no other systemic abnormalities were detected.

Under diagnostic suspicion of ARS, the proband's *FOXC1* and *PITX2* were sequenced after obtaining informed consent. Genomic DNA was isolated from peripheral blood leukocytes using the Wizard Genomic DNA Purification kit (Promega, Madison, WI, USA). All exons and their flanking intronic regions were amplified by polymerase chain reaction using primers designed by the authors (available on request), and Sanger sequencing was performed using an ABI Prism 3730xl Genetic Analyzer (Applied Biosystems, Foster City, CA, USA). A novel heterozygous 2-bp deletion (c.475_476delCT) in *PITX2*, which was predicted to result in a frameshift and premature termination of *PITX2* (p.Leu159Valfs*39), was detected. No pathogenic *FOXC1* variants were detected. Similar genetic analysis of the second daughter confirmed inheritance of the c.475_476delCT (p.Leu159Valfs*39) variant (Fig. 1).

The c.475_476delCT variant was absent in dbSNP (build 149), Exome Aggregation Consortium (<http://exac.broadinstitute.org/>), and Korean reference genome databases at the time of the study (2017). This *PITX2* c.475_476delCT variant can be considered a "pathogenic" variant according to the 2015 American College of Medical Genetics and Genomics and Association guidelines based on the following factors: (1) the variant is expected to cause premature termination (PVS1), (2) the variant is absent in large-population databases (PM2), and (3) patient phenotype is highly specific for the disease (PP4) [9].

Ten cases of genetically confirmed ARS have been reported in Korea, in addition to the present two cases. The clinical features, including ocular and extraocular symptoms, and molecular features of these cases are described in Table 1.

Glaucoma is observed in approximately 50% of the ARS cases; however, for the proband's daughters (III-1, 2, and 3), no glaucomatous optic nerve damage was detected despite the presence of signs consistent with ARS [10]. The first daughter (III-1) showed microdontia without other systemic abnormalities or ocular signs. Visual acuity and IOP were in the normal range, and anterior segment examination and optic disc were normal. The second daughter (III-2) showed a typical ocular anterior segment finding of ARS, namely, posterior embryotoxon. However, no other ocular findings such as iris atrophy, corectopia, or glaucomatous optic nerve damage were present. Similar to her elder sister, she had microdontia, but no other systemic abnormalities. The third daughter (III-3) underwent ophthalmologic examinations at an outside clinic, but no abnormalities were detected. She had neither microdontia nor systemic abnormalities.

In conclusion, we identified a novel pathogenic *PITX2* variant (c.475_476delCT;p.Leu159Valfs*39). This report will deepen our understanding of the genetic background of Korean ARS patients.

Authors' Disclosures of Potential Conflicts of Interest

We have no potential conflicts of interest relevant to this article to report.

Table 1. Clinical features of genetically confirmed Axenfeld-Rieger syndrome patients in Korea

Case No.	Sex/Age (year)	Ocular effects	Extraocular effects	Gene	Mutation	Reference
1	M/40	IOP Glaucoma Haab's striae Iris atrophy Corectopia Iridocorneal adhesion	Flat midface Hypertelorism Telecanthus Flat, broad nasal bridge	FOXC1	c.317delA	Kim <i>et al</i> [6]
2	M/12	IOP Glaucoma Haab's striae Iris hypoplasia Prominent iris processes Anterior insertion of the iris Broad-based synechia	Flat midface Hypertelorism Telecanthus Flat, broad nasal bridge	FOXC1	c.317delA	Kim <i>et al</i> [6]
3	F/11	IOP Glaucoma Haab's striae Iris hypoplasia Prominent iris processes Anterior insertion of the iris Broad-based synechia Posterior embryotoxon	Flat midface Hypertelorism Telecanthus Flat, broad nasal bridge	FOXC1	c.317delA	Kim <i>et al</i> [6]
4	F/10	IOP Glaucoma Haab's striae Iris hypoplasia Prominent iris processes Anterior insertion of the iris Broad-based synechia Posterior embryotoxon	Flat midface Hypertelorism Telecanthus Flat, broad nasal bridge	FOXC1	c.317delA	Kim <i>et al</i> [6]
5	M/80	IOP Glaucoma Iridocorneal adhesion Iris hypoplasia Band keratopathy	None	FOXC1	c.1142_1144insGGC	Yang <i>et al</i> [7]
6	F/53	Glaucoma Iridocorneal adhesion Iris hypoplasia Band keratopathy Retinal detachment	None	FOXC1	c.1362_1364insCGG	Yang <i>et al</i> [7]
7	M/49	Glaucoma Iridocorneal adhesion Iris hypoplasia Iris hole Corectopia	None	FOXC1	c.1362_1364insCGG c.1142_1144insGGC	Yang <i>et al</i> [7]
8	M/19	IOP Glaucoma Iridocorneal adhesion Iris hypoplasia	None	FOXC1	c.1362_1364insCGG	Yang <i>et al</i> [7]

(Continued to the next page)

Table 1. Continued

Case No.	Sex/Age (year)	Ocular effects	Extraocular effects	Gene	Mutation	Reference
9	F/4	IOP Glaucoma Iridocorneal adhesion Prominent Schwalbe's line Prominent iris processes Anterior insertion of the iris Corectopia Posterior embryotoxon	Microdontia	<i>PITX2</i>	c.300_301delinsT	Yun <i>et al</i> [8]
10	F/35	Prominent Schwalbe's line Iris atrophy Anterior insertion of the iris Prominent iris processes Corectopia Posterior embryotoxon	Microdontia Redundant periumbilical skin	<i>PITX2</i>	c.300_301delinsT	Yun <i>et al</i> [8]
11	F/46	IOP Glaucoma Corneal endothelial decompensation Iris atrophy Corectopia	None	<i>PITX2</i>	c.475_476delCT	This report
12	F/22	Posterior embryotoxon	Microdontia	<i>PITX2</i>	c.475_476delCT	This report

Abbreviation: IOP, increased intraocular pressure.

REFERENCES

- Chang TC, Summers CG, Schimmenti LA, Grajewski AL. Axenfeld-Rieger syndrome: new perspectives. *Br J Ophthalmol* 2012;96:318-22.
- Tumer Z and Bach-Holm D. Axenfeld-Rieger syndrome and spectrum of *PITX2* and *FOXC1* mutations. *Eur J Hum Genet* 2009;17:1527-39.
- Hjalt TA and Semina EV. Current molecular understanding of Axenfeld-Rieger syndrome. *Expert Rev Mol Med* 2005;7:1-17.
- Semina EV, Reiter R, Leysens NJ, Alward WL, Small KW, Datson NA, et al. Cloning and characterization of a novel bicoid-related homeobox transcription factor gene, RIEG, involved in Rieger syndrome. *Nat Genet* 1996;14:392-9.
- Reis LM, Tyler RC, Volkmann Kloss BA, Schilter KF, Levin AV, Lowry RB, et al. *PITX2* and *FOXC1* spectrum of mutations in ocular syndromes. *Eur J Hum Genet* 2012;20:1224-33.
- Kim GN, Ki CS, Seo SW, Yoo JM, Han YS, Chung IY, et al. A novel forkhead box C1 gene mutation in a Korean family with Axenfeld-Rieger syndrome. *Mol Vis* 2013;19:935-43.
- Yang HJ, Lee YK, Joo CK, Moon JI, Mok JW, Park MH. A family with Axenfeld-Rieger syndrome: report of the clinical and genetic findings. *Korean J Ophthalmol* 2015;29:249-55.
- Yun JW, Cho HK, Oh SY, Ki CS, Kee C. Novel c.300_301delinsT mutation in *PITX2* in a Korean family with Axenfeld-Rieger syndrome. *Ann Lab Med* 2013;33:360-3.
- Richards S, Aziz N, Bale S, Bick D, Das S, Gastier-Foster J, et al. Standards and guidelines for the interpretation of sequence variants: a joint consensus recommendation of the American College of Medical Genetics and Genomics and the Association for Molecular Pathology. *Genet Med* 2015;17:405-24.
- Allingham RR, Damji KF, Shields MB. Shields textbook of glaucoma. 6th ed, Philadelphia: Wolters Kluwer Health/Lippincott Williams & Wilkins, 2011: 227-35.